

New virtual orthodontic treatment system for indirect bonding using the stereolithographic technique

Kyoung-Hui Son, DDS,^a Jae-Woo Park, DDS, MSD, PhD,^b Dong-Keun Lee, DDS, MSD, PhD,^c
Ki-Dal Kim, DDS, MSD, PhD,^d Seung-Hak Baek, DDS, MSD, PhD^e

The purpose of this article is to introduce a new virtual orthodontic treatment (VOT) system, which can be used to construct three-dimensional (3D) virtual models, establish a 3D virtual setup, enable the placement of the virtual brackets at the predetermined position, and fabricate the transfer jig with a customized bracket base for indirect bonding (IDB) using the stereolithographic technique. A 26-year-old woman presented with anterior openbite, crowding in the upper and lower arches, and narrow and tapered upper arch, despite having an acceptable profile and balanced facial proportion. The treatment plan was rapid palatal expansion (RPE) without extraction. After 10 days of RPE, sufficient space was obtained for decrowding. After a 10-week retention period, accurate pretreatment plaster models were obtained using silicone rubber impression. IDB was performed according to the protocol of the VOT system. Crowding of the upper and lower arches was effectively resolved, and anterior openbite was corrected to normal overbite. Superimposition of the 3D virtual setup models (3D-VSM) and post-treatment 3D virtual models showed that the latter deviated only slightly from the former. Thus, the use of the VOT system helped obtain an acceptable outcome in this case of mild crowding treated without extraction. More cases should be treated using this system, and the pre- and post-treatment virtual models should be compared to obtain feedback regarding the procedure; this will support doctors and dental laboratory technicians during the learning curve. (*Korean J Orthod* 2011;41(2):138-146)

Key words: Virtual orthodontic treatment system, Indirect bonding, Stereolithographic technique

^aResident, Department of Orthodontics, Kooalldam Dental Hospital, Incheon, Korea.

^bClinical Professor, Department of Orthodontics, School of Dentistry, Seoul National University, Seoul, and Private Practice, Department of Orthodontics, Kooalldam Dental Hospital, Incheon, Korea.

^cClinical Professor, Department of Orthodontics, School of Dentistry, Seoul National University, Seoul, and Private Practice, Seongnam, Korea.

^dClinical Professor, Department of Orthodontics, School of Dentistry, Seoul National University, Seoul, and Private Practice, Suwon, Korea.

^eProfessor, Department of Orthodontics, School of Dentistry, Dental Research Institute, Seoul National University, Seoul, Korea.

Corresponding author: **Seung-Hak Baek.**

Department of Orthodontics, School of Dentistry, Dental Research Institute, Seoul National University, 28 Yeongeong-dong, Jongno-gu, Seoul 110-768, Korea.

+82 2 2072 3952; e-mail, drwhite@unitel.co.kr.

Received October 6, 2010; Last Revision January 2, 2011; Accepted January 5, 2011.

DOI:10.4041/kjod.2011.41.2.138

INTRODUCTION

Precise positioning of the bracket is paramount to achieve the full potential of the straight-wire appliance and improve the treatment results and reduce the treatment time.^{1,2} Although the indirect bonding (IDB) method enables precise placement of the brackets on the tooth surface, thereby reducing the chair time,³⁻⁹ it has a few disadvantages-cumbersome manual procedure, high cost, technique- and material-sensitivity, and significant learning curve.^{8,10,11}

Keim et al.¹⁰ and Sheridan⁸ reported that 10% to 12% of the orthodontists in the United States have used the IDB method. However, several studies have been undertaken to overcome the drawbacks of the

conventional IDB technique, such as the manner in which the brackets are applied to the plaster casts and the specialized materials and techniques used to fabricate the transfer trays and those required to bond the brackets to the teeth.^{9,11-16} A survey conducted among orthodontic residents in the United States revealed that 46% of them plan to use IDB in their clinical practice.¹⁷

Recent reports on the application of the computer-aided designing and manufacturing (CAD/CAM)

technology for establishing a virtual setup and fabricating transfer tray/jigs^{2,18,19} have greatly improved the IDB process. This case report introduces a new virtual orthodontic treatment system for constructing three-dimensional (3D) virtual models, executing a 3D virtual setup, facilitating the placement of the virtual brackets on the predetermined position, and fabricating the transfer jig with a customized bracket base for IDB using the stereolithographic technique.



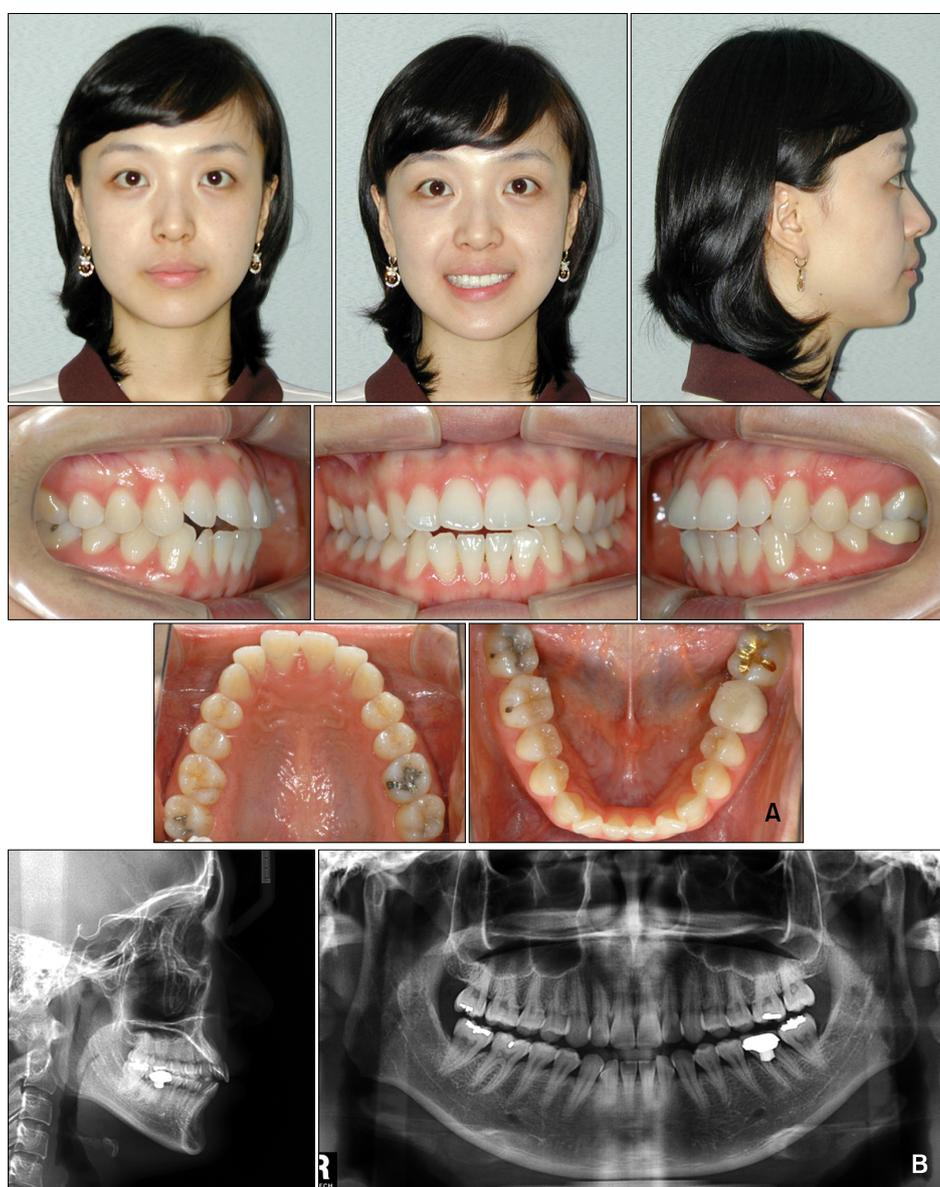

Fig 1. Initial records. A, Facial and intraoral photographs; B, lateral cephalogram and orthopantomogram.

DIAGNOSIS AND ETIOLOGY

A 26-year-old woman presented with anterior open-bite and crowding in the upper and lower arches, despite having an acceptable profile and balanced facial proportion (Fig 1). Intraoral examination revealed Class I canine and molar relationships and narrow and tapered upper dental arch (Fig 1). Cephalometric analysis indicated a Class I skeletal relationship and dentoalveolar openbite (Fig 1 and Table 1). The extent of upper incisor exposure in relation to the upper lip was within the normal range (3.6 mm, Table 1). History taking and habit evaluation revealed that she did not have a tongue thrusting habit.

TREATMENT OBJECTIVES

To reduce the crowding of the upper and lower arches while maintaining the patient’s profile, the non-extraction approach was chosen. Further, to correct the narrow and tapered upper arch form (Fig 1), surgically assisted rapid palatal expansion was recommended, considering the patient’s age. However, the patient refused surgery, and therefore, maxillary expansion was performed using a screw (Hyrax, Dentaaurum, Germany).

To correct the anterior openbite, intrusion of the upper posterior teeth using orthodontic mini-implants was planned because the patient’s upper incisor exposure

was normal (Table 1).

TREATMENT PROGRESS

Process of virtual orthodontic treatment system

Construction of 3D virtual models

In this case, after 10 days of maxillary expansion using a screw (Hyrax, Dentaaurum, Germany), sufficient space for decrowding was obtained. After a 10-week retention period, accurate pretreatment plaster models were obtained by silicone rubber impression with a centric occlusion (CO) wax bite. Then, 3D scanning of the plaster models was performed using a 3D scanner (noncontact laser scanner, Orapix, Seoul, Korea; accuracy, ± 20 μm). The acquired scan data were edited to obtain a pretreatment 3D virtual model using 3Txer program (Orapix, Seoul, Korea; Fig 2A).

Execution of the 3D virtual set-up and positioning of virtual brackets

The acquired arch form was compared with the commercially available preformed archwires by using the 3Txer program (Orapix, Seoul, Korea). The arch form most similar to that acquired was the Damon arch form (Ormco, Sybron Dental Specialties, Orange, CA, USA). By adjusting the arch form and width and

Table 1. Cephalometric summary

Measurement	Pre-treatment	Post-treatment	Retention
SNA (°)	79.8	79.8	79.7
SNB (°)	77.4	77.4	77.3
ANB (°)	2.4	2.4	2.4
FMA (°)	27.9	27.6	27.3
Overbite depth indicator (°)	66.4	66.4	66.1
Ricketts lower facial height (mm)	53.4	52.8	52.6
U1-FH (°)	115.9	113.7	113.8
Amount of U1 exposure to the upper lip (mm)	3.6	4.1	3.2
IMPA (°)	93.9	92.9	92.6

U1 means the upper central incisor.

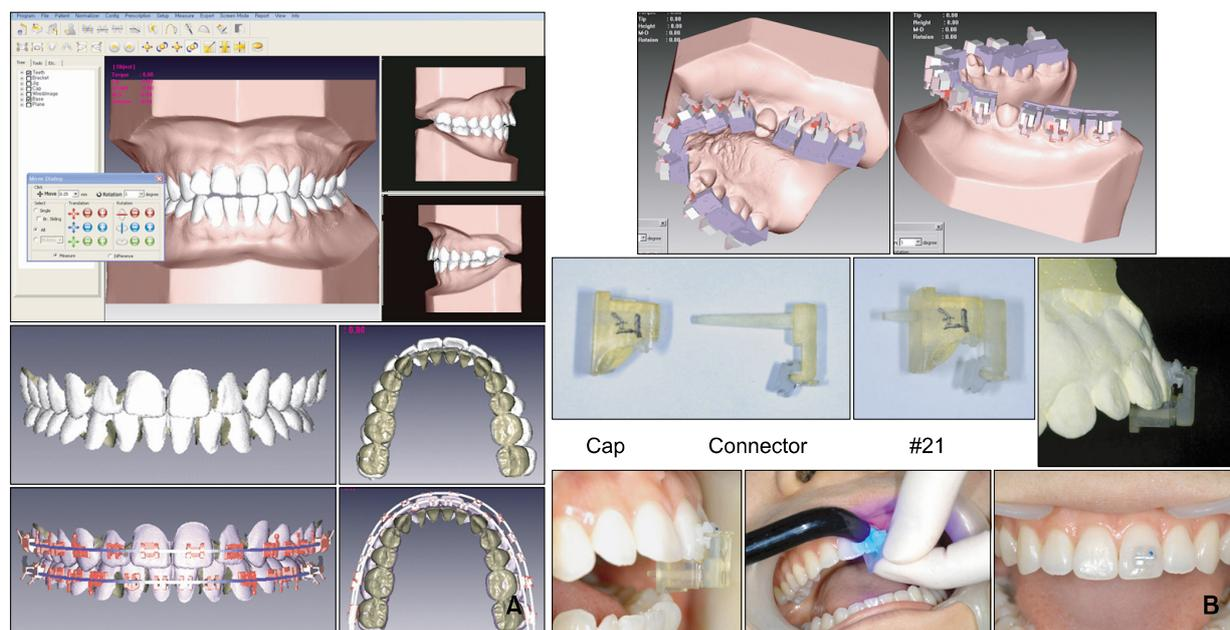

Fig 2. A, Construction of three-dimensional virtual models, establishment of the three-dimensional virtual setup, and positioning of the virtual brackets (from the top); **B**, Positioning of the virtual transfer jig, real transfer jig for the upper left central incisor, fabrication of a customized bracket base for the upper left central incisor, and indirect bonding procedure using the transfer jig (from the top).

relocating the individual tooth into Class I canine and molar relationship, on the basis of Andrews' 6 Keys to normal occlusion (Fig 2A),²⁰ a 3D virtual setup was constructed. Then, the prescribed virtual brackets were placed on the facial axis (FA) point with virtual 0.021×0.025 stainless steel wires (Fig 2A).

Positioning of the virtual transfer jig and fabrication of the real transfer jig using the stereolithographic technique

To ensure the accuracy of the customized bracket base, we checked for interference between the bracket base and the tooth surface. Then, the virtual transfer jig for each tooth was placed using a software program (3Txer, Orapix, Seoul, Korea, Fig 2B). The transfer jig consisted of a customized occlusal cap and a bracket-mounted connector.

The real transfer jig was fabricated using a stereolithographic rapid-prototyping machine (Viper 2, 3D systems, Circle Rock Hill, SC, USA) (Fig 2B). Accurate seating of the real transfer jig on the individual

tooth was crucial for the next step.

Fabrication of the customized bracket base

In the dental laboratory, the prescribed real brackets were combined with the real transfer jig. Adhesive paste (Transbond XT, 3M Dental Products, St Paul, MN, USA) was applied to the bracket base, and the bracket-real transfer jig complex was fitted over the pretreatment plaster models and was slightly cured to prepare customized bracket bases (Fig 2B).

Procedure for IDB

The degree of adaptation of the bracket-real transfer jig complex to the individual tooth was assessed. After etching the enamel surfaces with 37% phosphoric acid gel (3M Dental Products, St Paul, MN, USA) for 30 seconds, a primer (Transbond XT, 3M Dental Products, St Paul, MN, USA) was applied to the etched tooth surface in a thin film. During this procedure, care was taken to prevent saliva contamination and ensure prop-

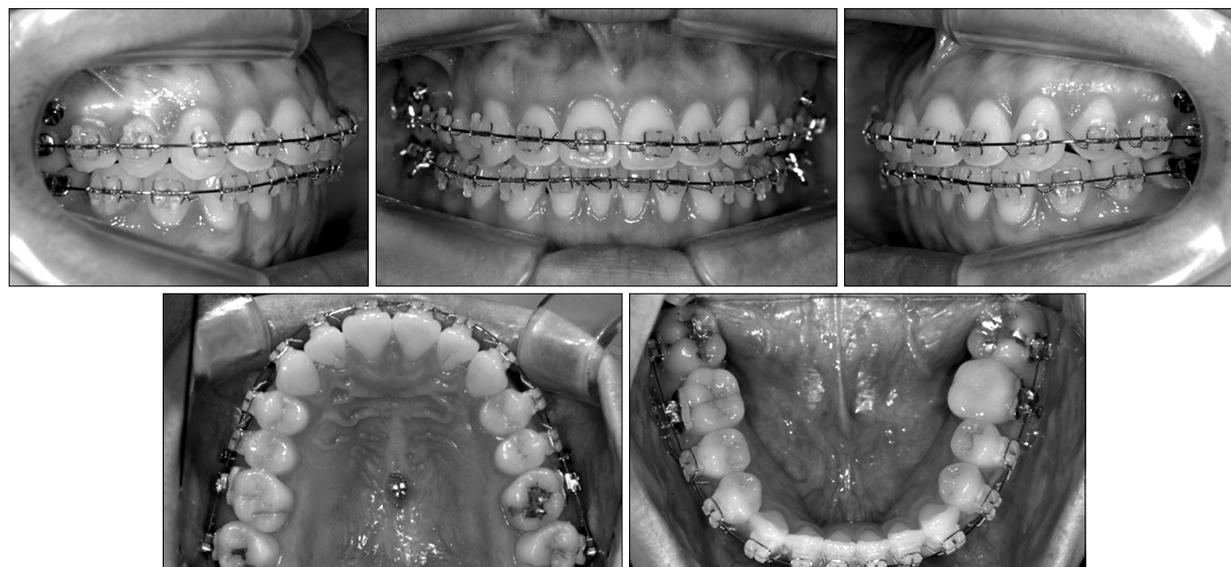

Fig 3. After 7 months of leveling/alignment and intrusion of the upper molars.

er isolation with cheek retractors. A small amount of adhesive paste (Transbond XT, 3M Dental Products, St Paul, MN, USA) was applied to the customized bracket bases. Then, the bracket-real transfer jig complex was mounted on the individual tooth and was slightly cured by applying finger pressure onto the tooth surfaces. After curing, the real transfer jig could be removed (Fig 2B).

After 10 days of maxillary expansion using a screw (Hyrax, Dentarum, Germany), sufficient space for decrowding was obtained. After a 10-week retention period, IDB was performed according to the protocol described above. An interval of 7 months was allowed for the leveling/alignment of the dentition and intrusion of the upper molars by using an elastomeric chain and orthodontic mini-implants in the buccal-attached gingival between the midpalatal area and the upper second premolar and between the midpalatal area and the first molar (length, 8 mm and 6 mm; diameter, 1.6 mm 1.6 mm, respectively; Jeil Med. Co. Seoul, Korea). At the end of this period, normal overbite and overjet were obtained (Fig 3). After 13 months of treatment, fixed lingual retainers were bonded on both the upper and lower anterior segments. A circumferential retainer was added to ensure stability in the upper arch.

RESULTS

There was no significant change in the patient's facial profile even after the decrowding of the upper and lower anteriors. Class I canine and molar relationships were well maintained (Fig 4). Because of the intrusion of the upper molars and uprighting of the upper and lower incisors, the anterior openbite was corrected to normal overbite (Fig 5). However, to prevent the compensatory extrusion of the lower molars during the intrusion of the upper posterior teeth, it was necessary to simultaneously apply the intrusive mechanics to the lower molars by using a lingual arch and orthodontic mini-implants. The change in the anterior overbite is essential during the intrusion of the molars. In addition, excessive use of the vertical elastics in the anterior teeth should be avoided to prevent a relapse of the anterior openbite.

Superimposition of pre- and post-treatment 3D virtual models showed that the upper and lower arches were moderately expanded, especially in the canine and premolar regions (Fig 6). Superimposition of the 3D virtual setup models and the post-treatment 3D virtual models showed that the final outcome was only slightly different from that predicted (Fig 6). The patient's profile and occlusion were well maintained after 6 months of retention (Fig 7).

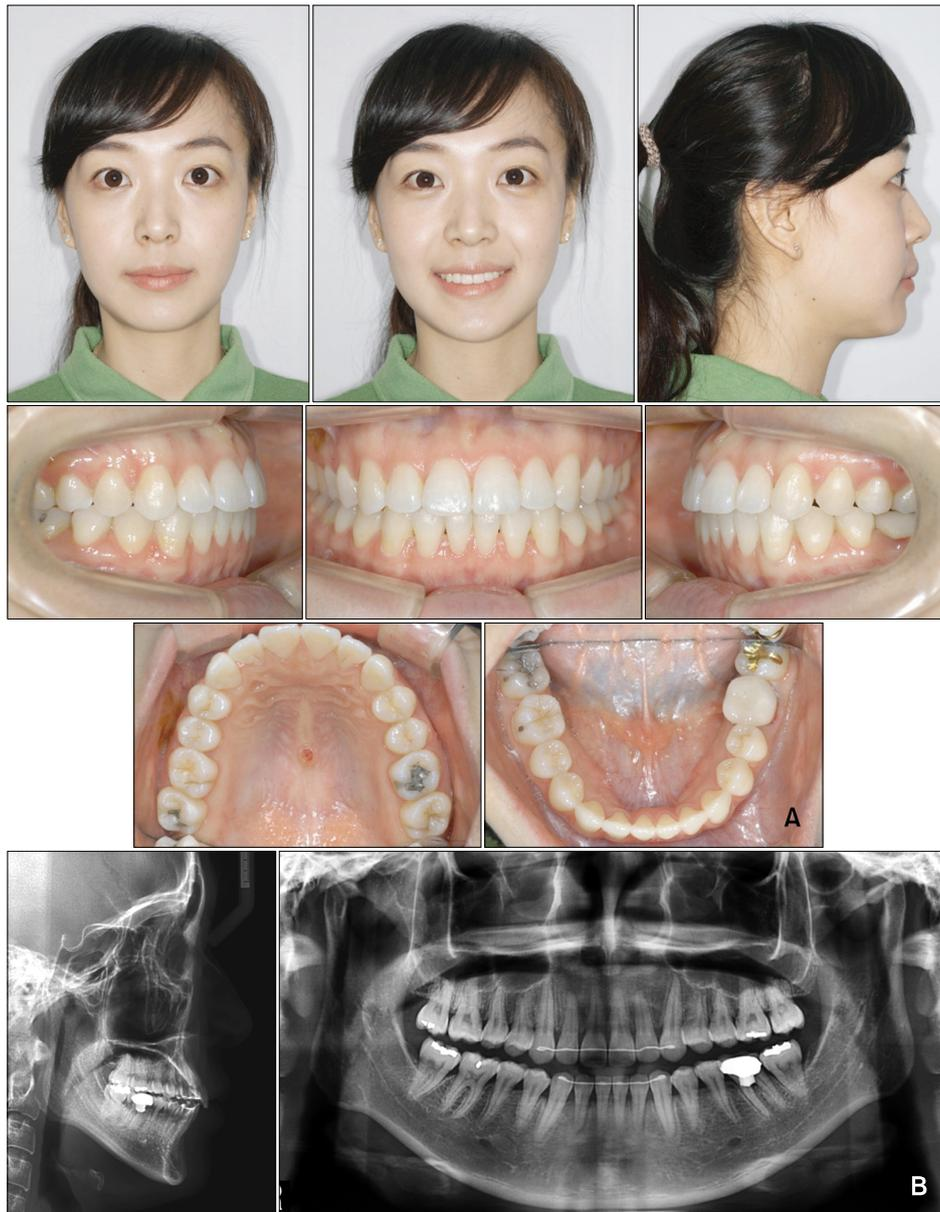

Fig 4. Treatment results. **A**, Facial and intraoral photographs; **B**, lateral cephalogram and orthopantomogram.

DISCUSSION

Sachdeva²¹ suggested that computer-aided 3D technology can provide 3D tools for diagnosis, monitoring, and patient communication as well as facilitate precise bracket bonding for customized orthodontic treatment. Garino and Garino²² reported that computer-aided IDB enables accurate placement of the brackets, while Ciuffolo et al.¹⁹ applied computer-aided technology to

develop a rapid prototyping procedure to facilitate the designing and production of individualized trays. If a virtual orthodontic treatment system can be developed, then each step of the treatment process, including the construction of a 3D virtual model, establishment of a 3D virtual setup, positioning of the virtual brackets and virtual transfer jig, fabrication of the real transfer jig using a stereolithographic technique, fabrication of the customized bracket base, and execution of the IDB

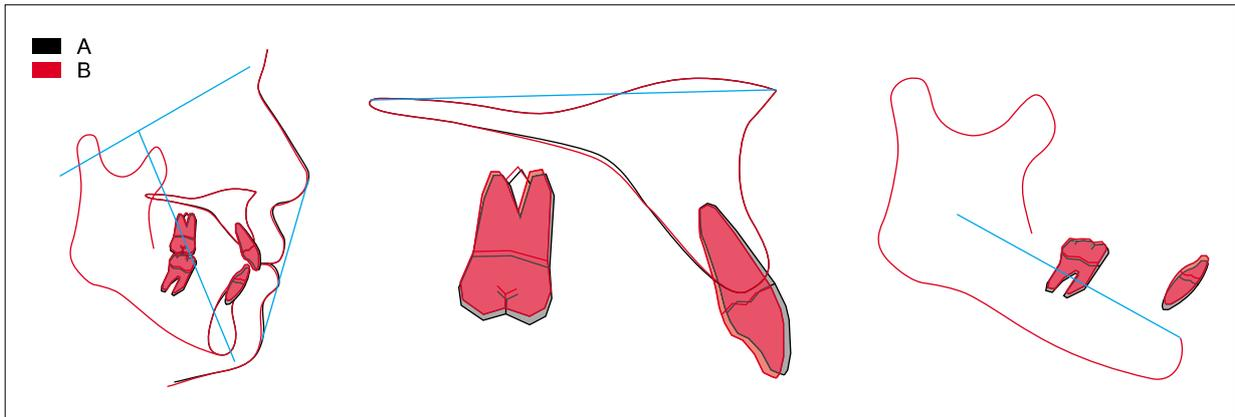

Fig 5. Superimposition of the pre- and post-treatment cephalometric tracings and the upper and lower dentition (from the left side). Black indicates pre-treatment and red, post-treatment.

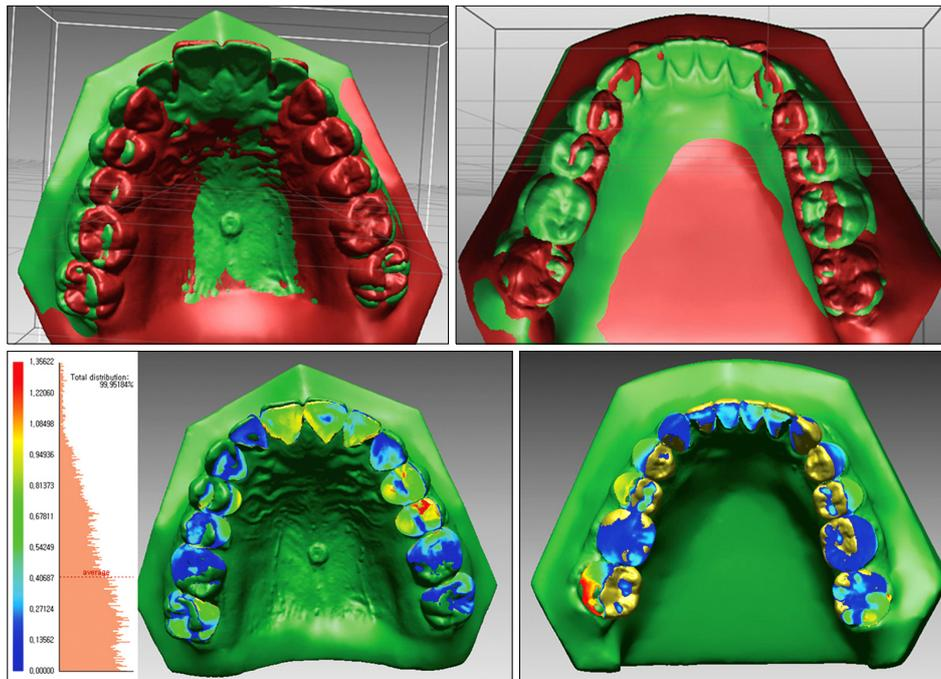

Fig 6. Superimposition of the pre- and post-treatment 3D virtual models and superimposition of the 3D virtual setup models and post-treatment 3D virtual models (from the top).

procedure, can be performed without significant errors.

Cho et al. recommended that a 3D virtual setup should aim at overcorrection for rotation up to 5 degree and tooth movement of 0.5 - 1.0 mm.²³ When checking the occlusion, the contact between the functional cusp and central fossa/marginal ridge should be balanced throughout the dentition. During virtual

bracket positioning, the facial axis points on the labial and buccal surfaces should be lined up under consideration of the curve of Spee.

Since the stability of the real transfer jig is paramount to successfully fabricating a customized bracket base and executing IDB, the occlusal coverage of the virtual transfer jig should be extended to the mesial

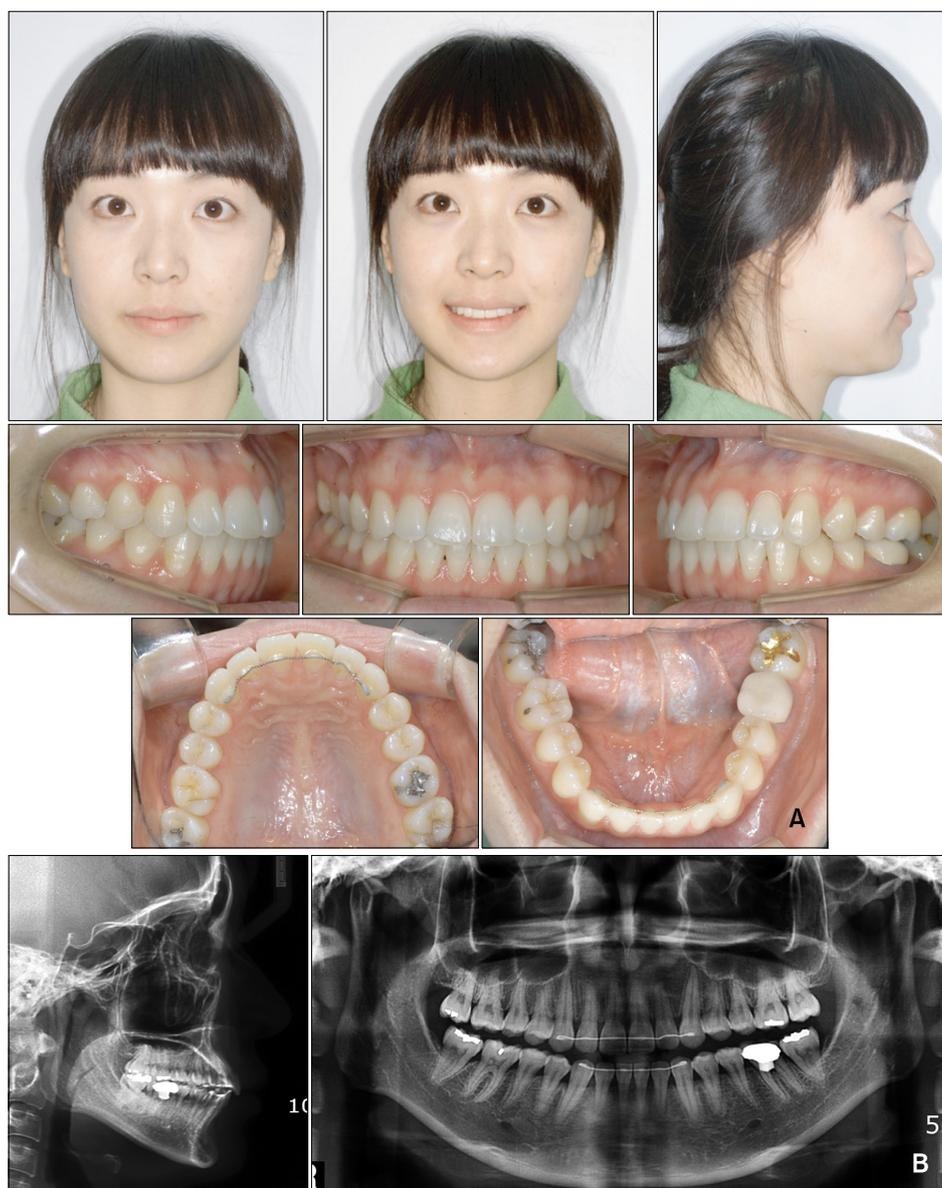

Fig 7. Retention results after 6 months. **A**, Facial and intraoral photographs; **B**, lateral cephalogram and orthopantomogram.

and distal marginal ridges and the labial/buccal and lingual line angles of each tooth crown. If there is interference between the bracket base and tooth surface, the bracket position should be changed or the colliding area of the bracket base should be marked for future grinding-out. Further, proper rigidity of the customized occlusal cap and bracket-mounted connector in real transfer jig should be ensured.

The dental laboratory technician should exercise

caution when preparing the bracket-real transfer jig complex and should apply an adequate amount of adhesive paste (Transbond XT, 3M Dental Products, St Paul, MN, USA) under the bracket base. During the light curing of the customized bracket base on the pre-treatment plaster models, care should be taken to avoid excessive finger pressure on the bracket-real transfer jig complex.

Before IDB, the fitness of the customized bracket

base and the stability of bracket-real transfer jig complex should be checked. The IDB procedure can be initiated from the posterior teeth and extended to the anterior teeth or vice versa. The crowded area should be bonded separately, or the procedure should be delayed until decrowding is completed.

Compared to the traditional method of manual set-up and fabrication of transfer jig, this new virtual orthodontic treatment system can optimize bracket positioning, reduce excessive laboratory burden, and provide several treatment-planning options. In addition, it can greatly facilitate the communication between the doctor, dental laboratory technician, and the patient.

CONCLUSION

The virtual orthodontic treatment system produced an acceptable treatment result in this case of mild crowding treated without extraction; additional cases should be treated using this system, and the post-treatment results should be compared with the 3D virtual setup models to obtain feedback. This will greatly support doctors and dental laboratory technicians during the learning curve.

REFERENCES

1. Andrews LF. The straight-wire appliance. *Br J Orthod* 1979;6:125-43.
2. Mayhew MJ. Computer-aided bracket placement for indirect bonding. *J Clin Orthod* 2005;39:653-60.
3. Silverman E, Cohen M. A report on a major improvement in the indirect bonding technique. *J Clin Orthod* 1975;9:270-6.
4. Moin K. Indirect bonding of orthodontic attachments. *Am J Orthod* 1977;72:261-75.
5. Simmons MD. Improved laboratory procedure for indirect bonding of attachments. *J Clin Orthod* 1978;12:300-2.
6. Thomas RG. Indirect bonding: simplicity in action. *J Clin Orthod* 1979;13:93-106.
7. White LW. A new and improved indirect bonding technique. *J Clin Orthod* 1999;33:17-23.
8. Sheridan JJ. The Readers' Corner. 1. Do you use indirect bonding? *J Clin Orthod* 2004;38:543-4.
9. Fortini A, Giuntoli F, Franchi L. A simplified indirect bonding technique. *J Clin Orthod* 2007;41:680-3.
10. Keim RG, Gottlieb EL, Nelson AH, Vogels DS 3rd. 2002 JCO study of orthodontic diagnosis and treatment procedures. Part 1. Results and trends. *J Clin Orthod* 2002;36:553-68.
11. Keim RG. The indirect approach. *J Clin Orthod* 2007;41:651-2.
12. White LW. An expedited indirect bonding technique. *J Clin Orthod* 2001;35:36-41.
13. Alpern MC, Primus C, Alpern AH. The AccuBond system for indirect orthodontic bonding. *J Clin Orthod* 2009;43:572-6.
14. Husain A, Ansari T, Mascarenhas R, Shetty S. A new approach to indirect bonding. *J Clin Orthod* 2009;43:652-4.
15. Sondhi A. Efficient and effective indirect bonding. *Am J Orthod Dentofacial Orthop* 1999;115:352-9.
16. Sondhi A. Effective and efficient indirect bonding: The Sondhi method. *Semin Orthod* 2007;13:43-57.
17. Noble J, Hechter FJ, Karaiskos NE, Lekic N, Wiltshire WA. Future practice plans of orthodontic residents in the United States. *Am J Orthod Dentofacial Orthop* 2009;135:357-60.
18. Redmond WJ, Redmond MJ, Redmond WR. The OrthoCAD bracket placement solution. *Am J Orthod Dentofacial Orthop* 2004;125:645-6.
19. Ciuffolo F, Epifania E, Duranti G, De Luca V, Raviglia D, Rezza S, et al. Rapid prototyping: a new method of preparing trays for indirect bonding. *Am J Orthod Dentofacial Orthop* 2006;129:75-7.
20. Andrews LF. The six keys to normal occlusion. *Am J Orthod* 1972;62:296-309.
21. Sachdeva RC. SureSmile technology in a patient-centered orthodontic practice. *J Clin Orthod* 2001;35:245-53.
22. Garino F, Garino GB. Computer-aided interactive indirect bonding. *Prog Orthod* 2005;6:214-23.
23. Cho MY, Choi JH, Lee SP, Baek SH. Three-dimensional analysis of the tooth movement and arch dimension changes in Class I malocclusions treated with first premolar extractions: a guideline for virtual treatment planning. *Am J Orthod Dentofacial Orthop* 2010;138:747-57.